IMAGE PRESENTATION

A Non-Odontoid Non-Hangman Axis Fracture

Odontoid veya Hangman Olmayan Axis Kırığı



D Hatice Seyma Akca,

Abdullah Algin

Department of Emergency Medicine, University of Health Sciences Umraniye Training and Research Hospital, Istanbul, Turkey

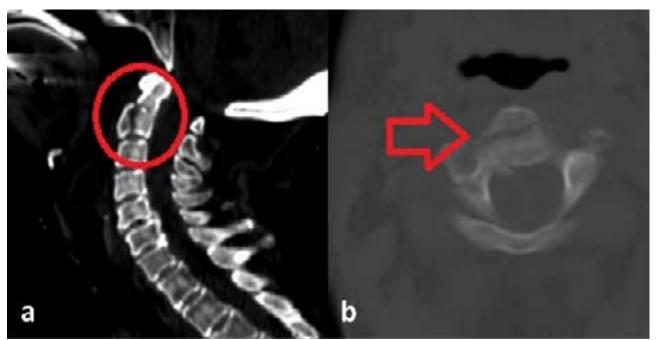

Figure 1: a) The sagittal reformatted image of cervical computed tomography b) The transverse reformatted image of cervical computed tomography

An 84-year-old female patient applied to the emergency service with neck pain. The patient fell lost in the bathroom. In the anamnesis of the patient, it is seen that she had diabetes mellistus, hypertension and no other history of disease. On her physical examination, the vital signs were with in normal limits and there was tenderness on both scapula and midline tenderness on cervical vertebra. Computed tomography showed fragmented fracture on cervical second vertebral corpus. The patient was discharged with a collar and analgesics. Axis fractures are classified into three groups. These are odontoid fractures, hangman fractures (traumatic spondylolysis) and non-odontoid non-hangman fractures (1). Odontoid and hangman fractures are relatively common fractures of the axis (1). Our case was nonodontoid non-hangman fracture which is the rarest type of axis fractures. In our case, conservative treatment was preferred because it was Benzel type 1 fracture and had no accompanying soft tissue injury (2).

Funding: We received no financial support for the research, authorship, or publication of this article.

Conflict of interest: We declare no conflict of interest.

Informed consent: We asked the patient to help us to publish the case report in an international journal for discussion, including disease symptoms, diagnosis, and image related content. The patient agreed us to use his medical records and signed the consent form.

REFERENCES

- 1. Benzel EC, Hart BL, Ball PA, Baldwin NG, Orrison WW, Espinosa M. Fractures of the C-2 vertebral body. J Neurosurg. 1994 Aug;81(2):206-212.
- Ryken TC, Hadley MN, Aarabi B, Dhall SS, Gelb DE, Hurlbert RJ, et al: Management of isolated fractures of the axis in adults. J Neurosurg. 2013;72 (2):132–150.

Correspondence: Serdar Özdemir, Site Mahallesi, Adıvar Sokak, No 44 Daire 15 Ümraniye, Istanbul, Turkey. E-mail: dr.serdar55@hotmail.com

Cite as: Ozdemir S, Akca HS, Algin A. Non-Odontoid Non-Hangman Axis Fracture. Phnx Med J. 2021;3(2):95.

Received: .22.02.2021 Accepted: 10.03.2021

